Open Access

Analgesic effect of iliopsoas plane block for hip fracture



Chun-Guang Wang^{1*}, Yang Yang¹, Ming-Yu Yang¹, Xiu-Li Wang² and Yan-Ling Ding¹

Abstract

Background: Hip fracture and surgery are associated with moderate to severe pain, which hampers early mobilization and extends the hospital stay. Femoral nerve block and fascia iliaca compartment block could provide effective postoperative pain relief. Unfortunately, they could weaken the strength of the quadriceps muscle and increase the risk of falls. Iliopsoas plane block (IPB) is a novel motor-sparing regional technique, which targets the sensory branches of the hip joint originating from the femoral nerve. However, the analgesic effect of IPB has not been confirmed yet.

Case presentation: In the present case series, IPB and lateral femoral cutaneous nerve block were implemented under the guidance of ultrasound for eight patients with hip fractures. The median (IQR) visual analog scale (VAS) score (0–10; 0: no pain, 10: worst pain) decreased from 1.5 (0.25–2) before IPB to 0 (0–0) 0.5h after IPB at rest. The median (IQR) VAS score decreased from 8 (7–8) before IPB to 2 (1–2) 0.5h after IPB during flexion of hip 30°. Pain score was no more than one at rest and three during flexion of the hip 30° within 48h after surgery. Furthermore, the MMT grades of quadriceps strength were no less than four after IPB.

Conclusions: Our case series firstly highlights that IPB might be an effective analgesic technique for hip fracture and surgery, while retaining motor function.

Keywords: Nerve block, Iliopsoas plane block, Hip fracture, Hip surgery, Analgesia

Background

It is recognized that hip fracture and surgery are associated with moderate to severe pain, which hampers early mobilization and extends the hospital stay. Peripheral nerve block technologies, such as femoral nerve block (FNB), fascia iliaca compartment block (FICB), and 3-in-1 femoral nerve block, have been used for analgesia perioperative analgesia in patients undergoing hip surgery for a long time (Li et al. 2019; Nie et al. 2015; Fournier et al. 1998). These analgesic techniques could provide effective postoperative pain relief and minimize the consumption of opioids. However, all of them could weaken the strength of the quadriceps muscle and increase the risk

*Correspondence: wangchunguang@163.com

¹ Department of Anesthesiology, The First Central Hospital of Baoding, Northern Great wall Street 320#, Baoding 071000, Hebei, China Full list of author information is available at the end of the article of falls. The pericapsular nerve group (PENG) block was successfully used for analgesia in patients with hip fracture and surgery, which was proved beneficial to early postoperative mobilization (Girón-Arango et al. 2018; Pascarella et al. 2021). However, quadriceps motor block after PENG block was reported by some recent researchers (Lin et al. 2021; Aliste et al. 2021; Yu et al. 2019).

Iliopsoas plane block (IPB), a novel motor-sparing technique described by Nielsen et al., targets selectively the sensory branches of the hip joint originating from the femoral nerve and accessory obturator nerve (Nielsen et al. 2018). Recently, a volunteer study indicated that IPB did not weaken the strength of the quadriceps muscle (Nielsen et al. 2020). However, the analgesic effect of IPB has never been confirmed. Herein, we share our experiences on the analgesic effect of IPB in eight patients with hip fractures.



© The Author(s) 2022. **Open Access** This article is licensed under a Creative Commons Attribution 4.0 International License, which permits use, sharing, adaptation, distribution and reproduction in any medium or format, as long as you give appropriate credit to the original author(s) and the source, provide a link to the Creative Commons licence, and indicate if changes were made. The images or other third party material in this article are included in the article's Creative Commons licence, unless indicated otherwise in a credit line to the material. If material is not included in the article's Creative Commons licence and your intended use is not permitted by statutory regulation or exceeds the permitted use, you will need to obtain permission directly from the copyright holder. To view a copy of this licence, visit http://creativecommons.org/licenses/by/4.0/. The Creative Commons Public Domain Dedication waiver (http://creativecommons.org/publicdomain/zero/1.0/) applies to the data made available in this article, unless otherwise stated in a credit line to the data.

Case presentation

In this case series, eight patients (one man and seven women) with femoral neck fracture were scheduled for surgery, including an internal screw fixation, three total hip arthroplasties, and four hip hemiarthroplasties. The demographics of patients were shown in Table 1. Fasting was required routinely before operation. Intravenous access was opened, and electrocardiogram, noninvasive blood pressure, and pulse oxygen saturation were monitored routinely in the theater. All nerve block procedures were performed by the same senior anesthesiologist before anesthesia induction, whereas follow-ups were accomplished by junior anesthesiologists.

Prior to general anesthesia, IPB was implemented under the guidance of ultrasound as reported by Nielsen et al. (2020). In order to evaluate the analgesic effect after IPB, any sedative drug was not given. With a supine position, a low-frequency ultrasound probe was placed distal to the anterior superior iliac spine in the transverse plane. Then, the probe was gyrated in an anticlockwise direction about 30° and slid along the inguinal ligament until the head of the femur entered the acetabular rim. After a local infiltration of 1% lidocaine, a needle was penetrated through the sartorius and iliopsoas muscle and reached into the iliopsoas plane between the iliopsoas muscle and the iliofemoral ligament (Fig. 1a). After the position of the needle tip has been confirmed, 10 ml of 0.5% ropivacaine containing 5 mg dexamethasone was injected. With 5 ml of 0.5% ropivacaine containing 2.5 mg of dexamethasone, the ultrasound-guided lateral femoral cutaneous nerve block was performed as reported by Vilhelmsen et al. (Fig. 1b) (Vilhelmsen et al. 2019).

Anesthesia induction was performed after confirming the effect of the nerve block. Propofol, remifentanil, sevoflurane, and cisatracurium were used for anesthesia induction and maintenance. Ventilation by laryngeal mask, end-tidal carbon dioxide was maintained at 35 to 40mmHg. During the operation, the bispectral index was maintained at 45 to 55, and the fluctuation of mean artery pressure and heart rate was not more than $\pm 10\%$ of the baseline value.

The operations took 60–130 min. After the operation, flurbiprofen 50 mg was administrated by intravenous injection for 3 days, twice a day. Opioids (dezocine, butorphanol, and oxycodone) were used for rescue analgesia. The postoperative pain and quadriceps strength were assessed respectively by the visual analog scale (VAS) (0–10; 0: no pain, 10: worst pain) and manual muscle testing grades (MMT grades) (0–5; 0: no muscle contraction, 5: can bear full resistance) in post-anesthesia care unit (PACU), at 0.5h after block and 2, 4, 6, 24, and 48 h after surgery. The VAS score, MMT grades, and opioid consumption were shown in Table 1 and Fig. 2.

Discussion and conclusions

In the present case series, the median (IQR) VAS score decreased from 1.5 (0.25–2) before IPB to 0 (0–0) 0.5h after IPB at rest. The median (IQR) VAS score decreased

 Table 1
 Patient demographics, VAS score, MMT grades, and opioid consumption

| Case | Age (year) | ASA status | BMI | Type of surgery | VAS at rest preoperative, at 0.5h after the block, in PACU and at 2, 4, 6, 24, and 48h after surgery | VAS during flexion of hip 30° preoperative, at 0.5h after the block, in PACU and 2, 4, 6, 24, and 48h after surgery | MMT grades at 0.5h after block, in PACU and 2, 4, 6, 24, and 48h after surgery | Opioid consumption 48h after surgery (morphine equivalent, mg) |
|------|------------|------------|------|-----------------------------|---|---|--|--|
| 1 | 17 | | 19.0 | Internal fixation | 0, 0, 0, 0, 0, 0, 0, 0, 0 | 0, 0, 0, 1, 1, 1, 0, 0 | 5, 5, 5, 5, 5, 5, 5 | 0 |
| 2 | 77 | II | 17.9 | Hip hemiarthro- plasty | 1, 0, 0, 1, 1, 2, 0, 0 | 8, 2, 0, 2, 2, 3, 1, 1 | 4, 4, 4, 4, 4, 5, 5 | 3 |
| 3 | 58 | II | 22.2 | Hip hemiarthro- plasty | 2, 0, 0, 1, 1, 1, 0, 0 | 8, 3, 1, 2, 2, 2, 1, 1 | 4, 4, 5, 5, 5, 5, 5 | 5 |
| 4 | 63 | II | 21.9 | Total hip arthro- plasty | 1, 0, 0, 0, 0, 0, 0, 0, 0 | 8, 1, 0, 0, 0, 0, 0, 0, 0 | 4, 4, 4, 4, 4, 4, 5 | 2 |
| 5 | 83 | ll | 22 | Hip hemiarthro- plasty | 0, 0, 0, 1, 1, 1, 1, 1, 0 | 7, 2, 0, 2, 2, 2, 2, 1 | 4, 4, 4, 4, 4, 4, 4 | 4 |
| 6 | 77 | III | 29.3 | Hip hemiarthro- plasty | 2, 0, 0, 0, 0, 0, 0, 0, 0 | 8, 1, 0, 0, 0, 0, 1, 1 | 4, 4, 5, 5, 5, 5, 5 | 6 |
| 7 | 69 | II | 32.3 | Total hip arthro- plasty | 2, 0, 0, 0, 0, 0, 0, 0, 0 | 8, 2, 2, 1, 1, 1, 1, 1, 1 | 4, 4, 4, 5, 5, 5, 5 | 0 |
| 8 | 70 | II | 21.5 | Total hip arthro- plasty | 4, 1, 2, 0, 0, 0, 0, 0, 0 | 7, 2, 3, 2, 2, 2, 1, 1 | 4, 4, 5, 5, 5, 5, 5 | 0 |

M Male, F Female, ASA American Society of Anesthesiologists, VAS Visual analog scale, MMT Manual muscle testing, PACU Post-anesthesia care unit

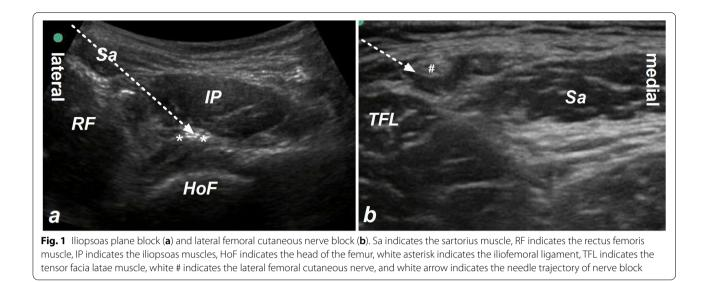

from 8 (7-8) before IPB to 2 (1-2) 0.5h after IPB during flexion of hip 30°. Moreover, the pain score was no more than one at rest and three during flexion of the hip at 30° within 48h after surgery. These results suggested IPB could improve pain effectively of hip fracture and surgery, which were consistent with our assumptions. Furthermore, the MMT grades of quadriceps strength were no less than four after IPB. All patients were able to fully participate in physiotherapy, and there were no falls happened in the hospital. The above results suggested IPB could provide good pain relief, while retaining motor function. Although a recent volunteer study indicated that IPB did not weaken the strength of the quadriceps muscle (Nielsen et al. 2020), the MMT grades were four after IPB in this case series. This divergence might be interpreted by the discrepancy of local anesthetic volumes (5 ml vs 10 ml). The two-fold increase in volume for IPB might lead to enlarge the spread of ropivacaine along the articular branches to the trunk of the femoral nerve, causing a motor block. The optimum capacity of local anesthetics for IPB needs to be explored in future research.

The innervation of the hip joint is complicated. The great majority of nociceptors are located in the anterior part of the capsule of the hip joint rather than the posterior capsule, which indicates that the anterior capsule is the main target of postoperative analgesia after hip surgery (Simons et al. 2015). According to the evidence of the neuroanatomy of the hip, the anterior capsule was innervated by the femoral nerve, obturator nerve, and accessory obturator nerve (if exist) (Birnbaum et al. 1997; Short et al. 2018). A recent study suggested that obturator nerve block could not

improve pain after hip surgery, but would increase the risk of adductor paralysis (Nielsen et al. 2019). Therefore, with good reasons, we believe that the femoral nerve is the key target for postoperative analgesia after a hip surgery. However, FNB could paralyze the quadriceps muscle, delay discharge, and even increase the risk of fall (Kuchálik et al. 2017). PENG block, as a motor-sparing technique, was confirmed effectively on analgesia for patients with hip fracture and surgery (Girón-Arango et al. 2018; Pascarella et al. 2021). However, some recent research reported that PENG blocks could not seem to circumvent a motor block. Aliste et al. found that 45-50% of subjects with PENG block experienced some paresis or paralysis of knee extension (Aliste et al. 2021). The same result was revealed in the study by Lin et al. (2021). PENG block targets the higher branches of the femoral nerve proximal to the inguinal ligament, which causes a spread toward the trunk of the femoral nerve easily. On the contrary, IPB targets the lower sensory branches of the hip joint that originated from the femoral nerve (Nielsen et al. 2018). Moreover, the discrepancy of the local anesthetic capacity used for PENG block and IPB could be another explanation. The capacity of ropivacaine for IPB is significantly less than the PENG block. The four-fold increase of the capacity for PENG block may cause the extensive spread of local anesthetic along the articular branches to the trunk of the femoral nerve, resulting in quadriceps weakness (Endersby et al. 2021). More neuroanatomical studies and clinical trials are needed to be explored about the difference in analgesic effect and motor block between PENG block and IPB for hip fracture and surgery.

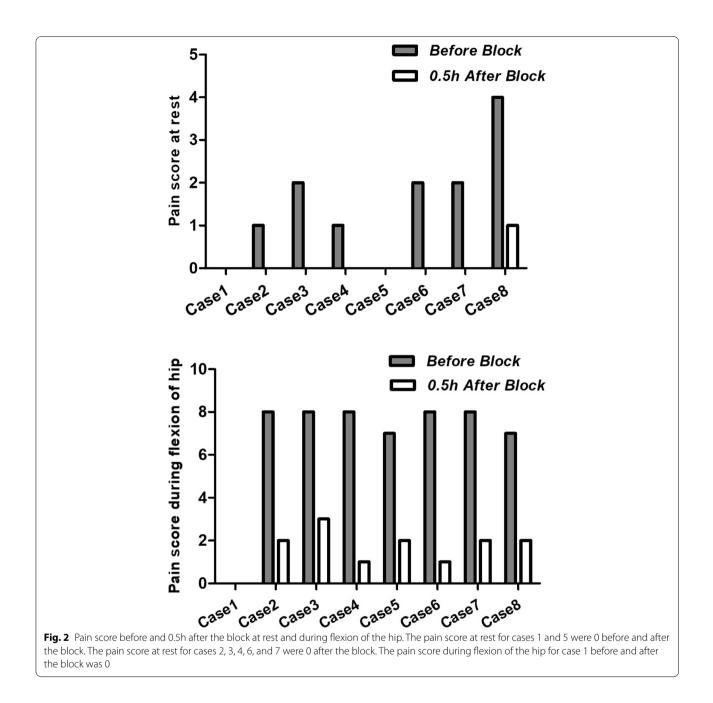

In conclusion, IPB may be an effective analgesic technique for hip fracture and surgery, while retaining motor function. More studies are needed to further confirm the validity of IPB and its optimum volume of local anesthetic.

Abbreviations

FNB: Femoral nerve block; FICB: Fascia iliaca compartment block; IPB: Iliopsoas plane block; VAS: Visual analog scale; MMT: Manual muscle testing; PACU: Post-anesthesia care unit.

Acknowledgements

Not applicable.

Authors' contributions

CGW: designed the study, blocked the execution, and drafted and revised the manuscript. YY, MYY, and YLD: contributed to the acquisition and analysis of the data. XLW: contributed to the critical revision and language editing of the manuscript. The author(s) read and approved the final manuscript.

Funding

There are no funds for this study.

Availability of data and materials

The datasets used and/or analyzed during the current study are available from the corresponding author on reasonable request.

Declarations

Ethics approval and consent to participate

All procedures performed in these studies involving human participants were in accordance with the ethical standards of the institution and/or national research committee. This study obtained approval from the Ethical Committee of the First Central Hospital of Baoding (NO. [2021] 181). Informed consent was obtained from all individual participants included in the study.

Consent for publication

Written informed consent was obtained from the patient and spouse who is the next of kin to get this case published in a medical journal.

Competing interests

The authors declare that they have no competing interests.

Author details

¹Department of Anesthesiology, The First Central Hospital of Baoding, Northern Great wall Street 320#, Baoding 071000, Hebei, China. ²Department of Anesthesiology, The Third Hospital of Hebei Medical University, Shijiazhuang 050051, China.

Received: 10 January 2022 Accepted: 5 February 2022 Published online: 14 April 2022

References

- Aliste J, Layera S, Bravo D, Jara Á, Muñoz G, Barrientos C, et al. Randomized comparison between pericapsular nerve group (PENG) block and suprainguinal fascia iliaca block for total hip arthroplasty. Reg Anesth Pain Med. 2021;46(10):874–8. https://doi.org/10.1136/rapm-2021-102997.
- Birnbaum K, Prescher A, Hessler S, Heller KD. The sensory innervation of the hip joint—an anatomical study. Surg Radiol Anat. 1997;19(6):371–5. https:// doi.org/10.1007/BF01628504.
- Endersby RVW, Moser JJ, Ho ECY, Yu HC, Spencer AO. Motor blockade after iliopsoas plane (IPB) and pericapsular nerve group (PENG) blocks: a little may go a long way. Acta Anaesthesiol Scand. 2021;65(1):135–6. https:// doi.org/10.1111/aas.13707.
- Fournier R, Van Gessel E, Gaggero G, Boccovi S, Forster A, Gamulin Z. Postoperative analgesia with "3-in-1" femoral nerve block after prosthetic hip surgery. Can J Anaesth. 1998;45(1):34–8. https://doi.org/10.1007/BF030 11989.
- Girón-Arango L, Peng PWH, Chin KJ, Brull R, Perlas A. Pericapsular nerve group (PENG) block for hip fracture. Reg Anesth Pain Med. 2018;43(8):859–63. https://doi.org/10.1097/AAP.00000000000847.
- Kuchálik J, Magnuson A, Lundin A, Gupta A. Local infiltration analgesia or femoral nerve block for postoperative pain management in patients undergoing total hip arthroplasty. A randomized, double-blind study. Scand J Pain. 2017;16:223–30. https://doi.org/10.1016/j.sjpain.2017.05. 002.
- Li J, Dai F, Chang D, Harmon E, Ibe I, Sukumar N, et al. A practical analgesia approach to fragility hip fracture: a single-center, retrospective, cohort study on femoral nerve block. J Orthop Trauma. 2019;33(4):175–9. https:// doi.org/10.1097/BOT.00000000001391.
- Lin DY, Morrison C, Brown B, Saies AA, Pawar R, Vermeulen M, et al. Pericapsular nerve group (PENG) block provides improved short-term analgesia compared with the femoral nerve block in hip fracture surgery: a singlecenter double-blinded randomized comparative trial. Reg Anesth Pain Med. 2021;46(5):398–403. https://doi.org/10.1136/rapm-2020-102315.
- Nie H, Yang YX, Wang Y, Liu Y, Zhao B, Luan B. Effects of continuous fascia iliaca compartment blocks for postoperative analgesia in patients with hip fracture. Pain Res Manag. 2015;20(4):210–2. https://doi.org/10.1155/2015/872651.
- Nielsen ND, Greher M, Moriggl B, Hoermann R, Nielsen TD, Børglum J, et al. Spread of injectate around hip articular sensory branches of the femoral

nerve in cadavers. Acta Anaesthesiol Scand. 2018;62(7):1001–6. https://doi.org/10.1111/aas.13122.

- Nielsen ND, Madsen MN, Østergaard HK, Bjørn S, Pedersen EM, Nielsen TD, et al. An iliopsoas plane block does not cause motor blockade-a blinded randomized volunteer trial. Acta Anaesthesiol Scand. 2020;64(3):368–77. https://doi.org/10.1111/aas.13498.
- Nielsen ND, Runge C, Clemmesen L, Børglum J, Mikkelsen LR, Larsen JR, et al. An obturator nerve block does not alleviate postoperative pain after total hip arthroplasty: a randomized clinical trial. Reg Anesth Pain Med. 2019;44(4):rapm-2018-100104. https://doi.org/10.1136/ rapm-2018-100104.
- Pascarella G, Costa F, Del Buono R, Pulitanò R, Strumia A, Piliego C, et al. Impact of the pericapsular nerve group (PENG) block on postoperative analgesia and functional recovery following total hip arthroplasty: a randomised, observer-masked, controlled trial. Anaesthesia. 2021;76(11):1492–8. https://doi.org/10.1111/anae.15536.
- Short AJ, Barnett JJG, Gofeld M, Baig E, Lam K, Agur AMR, et al. Anatomic study of innervation of the anterior hip capsule: implication for image-guided intervention. Reg Anesth Pain Med. 2018;43(2):186–92. https://doi.org/10. 1097/AAP.000000000000001.
- Simons MJ, Amin NH, Cushner FD, Scuderi GR. Characterization of the neural anatomy in the hip joint to optimize periarticular regional anesthesia in total hip arthroplasty. J Surg Orthop Adv. 2015;24(4):221–4. https://doi.org/10.1002/sce.3730300316.
- Vilhelmsen F, Nersesjan M, Andersen JH, Danker JK, Broeng L, Hägi-Pedersen D, et al. Lateral femoral cutaneous nerve block with different volumes of Ropivacaine: a randomized trial in healthy volunteers. BMC Anesthesiol. 2019;19(1):165. https://doi.org/10.1186/s12871-019-0833-4.
- Yu HC, Moser JJ, Chu AY, Montgomery SH, Brown N, Endersby RVW. Inadvertent quadriceps weakness following the pericapsular nerve group (PENG) block. Reg Anesth Pain Med. 2019;44(5):611–3. https://doi.org/10.1136/ rapm-2018-100354.

Publisher's Note

Springer Nature remains neutral with regard to jurisdictional claims in published maps and institutional affiliations.

Ready to submit your research? Choose BMC and benefit from:

- fast, convenient online submission
- thorough peer review by experienced researchers in your field
- rapid publication on acceptance
- support for research data, including large and complex data types
- gold Open Access which fosters wider collaboration and increased citations
- maximum visibility for your research: over 100M website views per year

At BMC, research is always in progress.

Learn more biomedcentral.com/submissions

